## Clinical Cases

#### camels



Signs: Continuous yawing - Lateral recumbency - Paralysis Disease: Camel Rabies

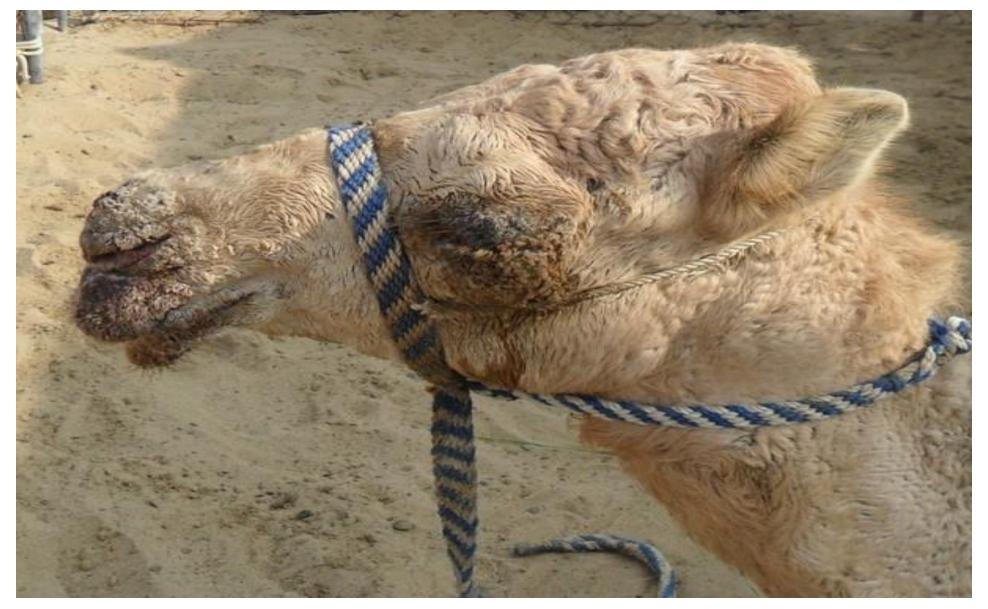

Signs: Crusted lesions around lips, nostrils and eye lids Disease: Camel Pox

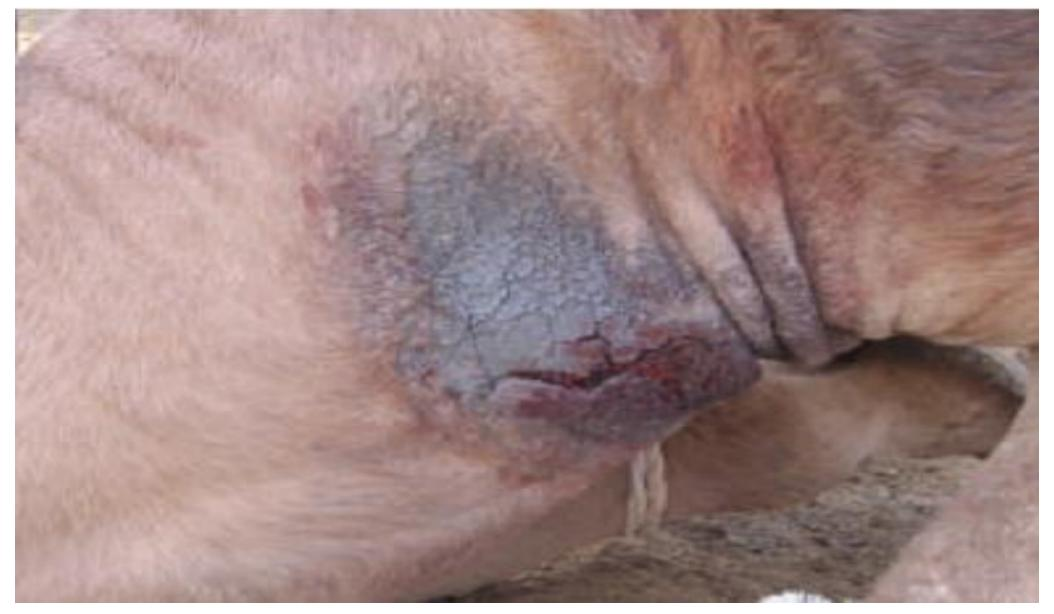

Signs: Necrosis and black coloration of skin with alopecia Disease: Contagious Skin Necrosis

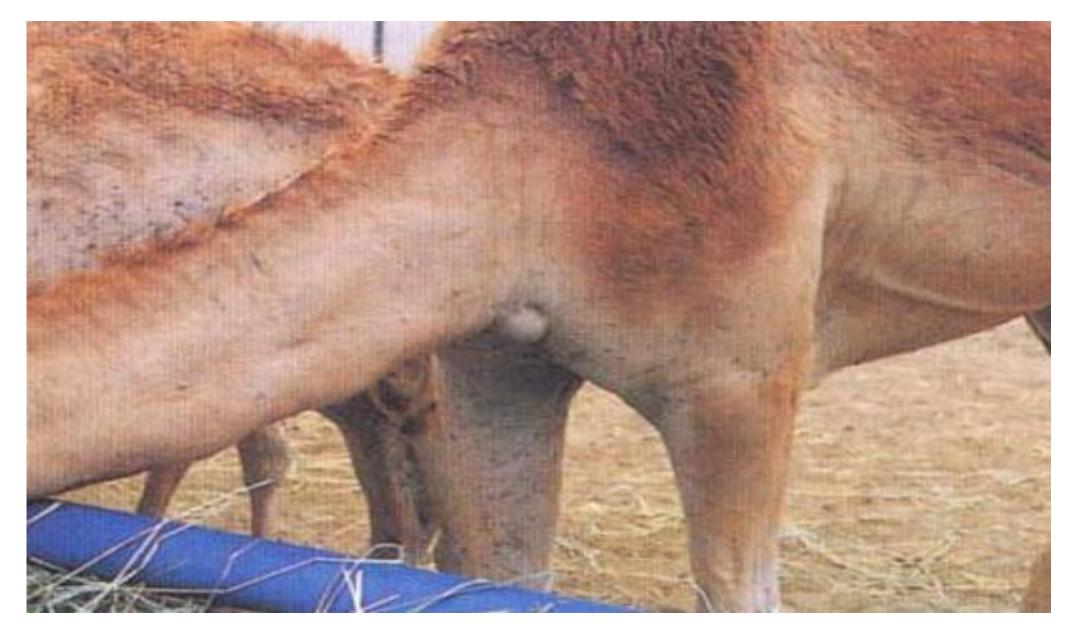

Signs: Cold, painless abscess at inferior cervical lymph node Disease: Camel Caseous Lymphadenitis

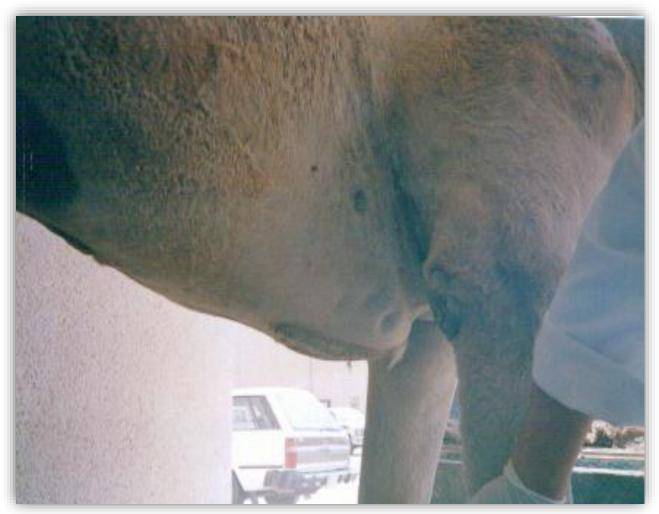



Signs: Sever emaciation – Hollow left flank region – Disappearance of hump – Muscle atrophy at rear quarter Ventral abdominal edema with pitting under pressure Disease: Camel Trypanosomiasis



Signs: Generalized alopecia – Sandy appearance Disease: Camel Mange



Signs: Circular alopecia around eye and lips and at neck Disease: Camel Dermatophytosis

## Clinical Cases

### **Equines**

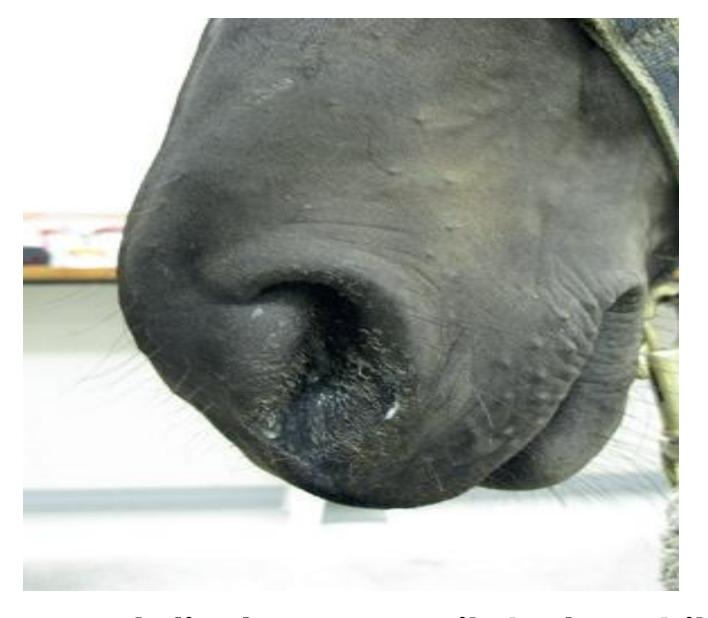

Signs: Serous nasal discharges – Dilated nostril Disease: Equine Influenza

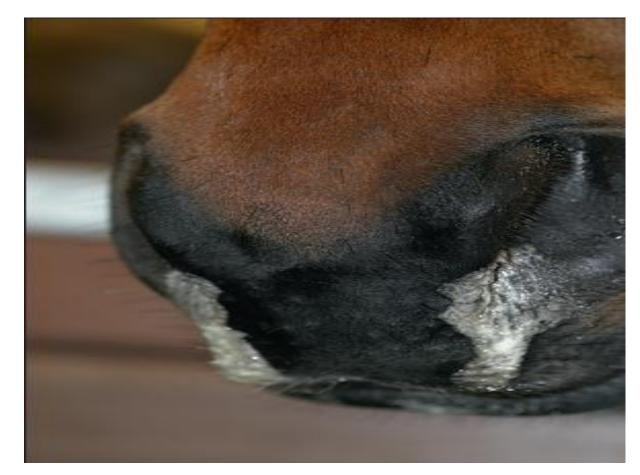

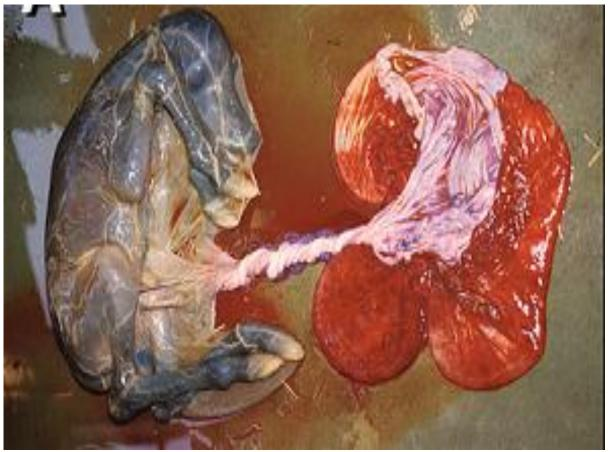

Signs: Seromucoid nasal discharge – Dilated nostril

Signs: Aborted fetus attached to placenta

**Disease: Equine Viral Rhinopneumonitis** 

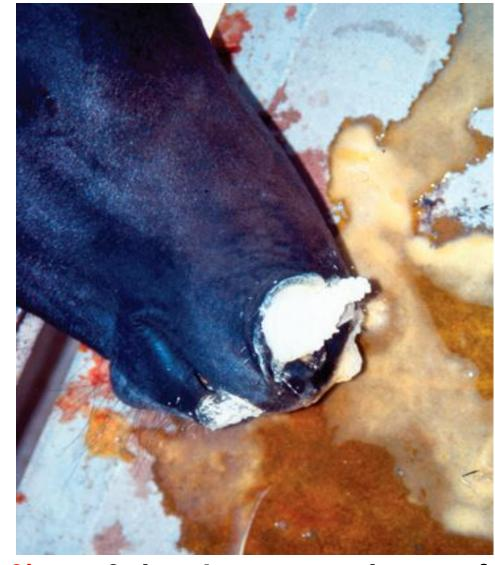

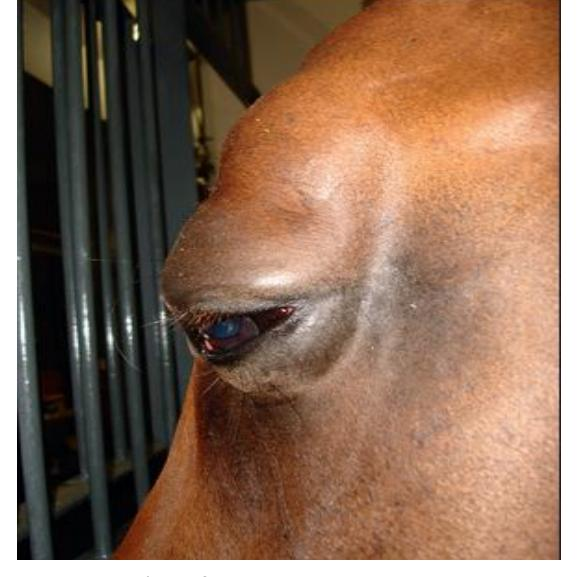

Signs: Subcutaneous edema of eyelids and supraorbital fossa

Disease: African Horse Sickness (Cardiac form)

Signs: Copious frothy and mucopurulent discharges from nostrils

Disease: African Horse Sickness (Pulmonary form)

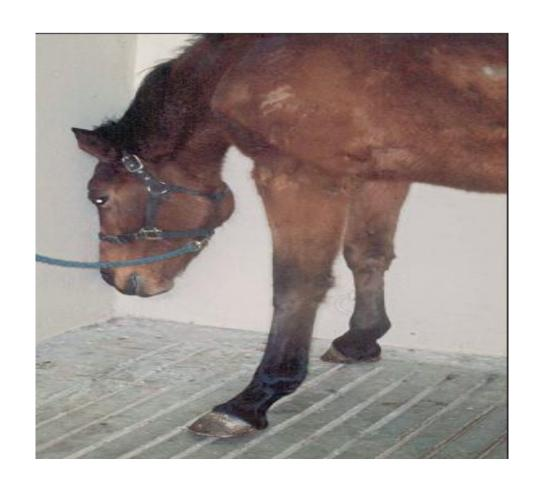

Signs: Hanging head – Dull mentation – Wide stance of forelimbs Disease: Equine Encephalomyelitis

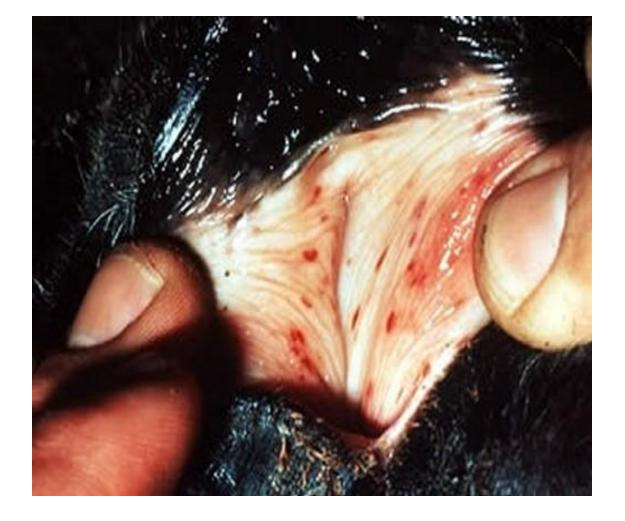

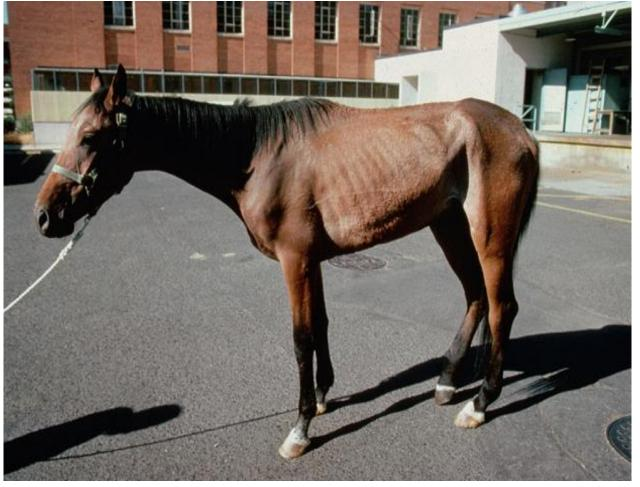

Signs: Severe emaciation – appearance of ribs – Dull mentation – Hollow flank region

Pale vulvar mucous membrane with petechial hemorrhage Disease: Equine Infectious Anemia

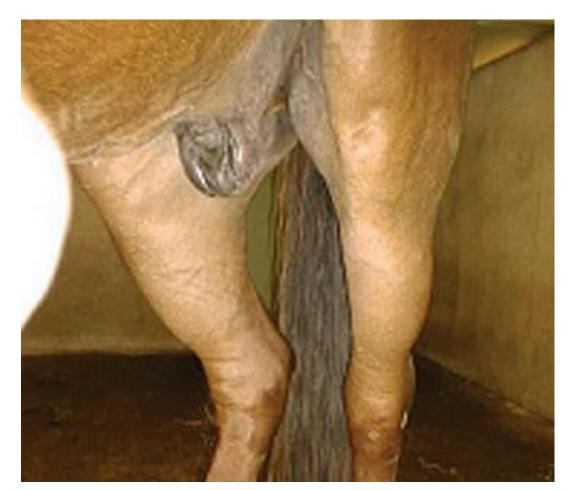

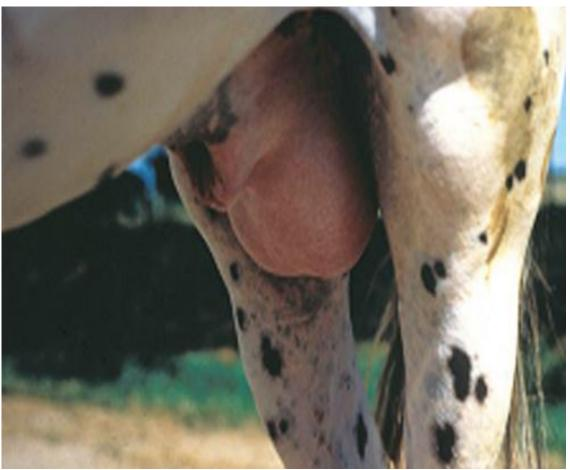

Signs: Scrotal, Preputial and hind limbs edema

**Disease:** Equine Viral Arteritis

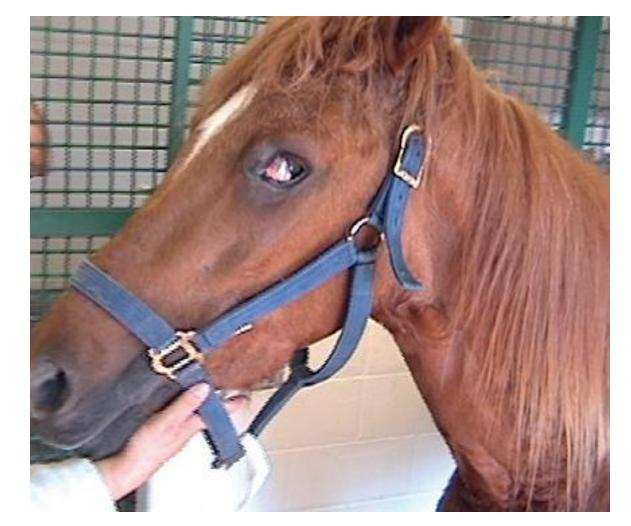

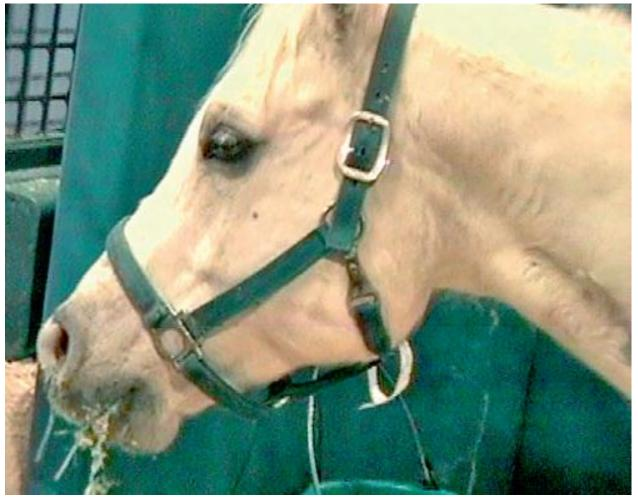

Signs: Masseter Muscle contraction with drooling of food – Dilated nostril Protruded 3<sup>rd</sup> eye lid – Dilated nostril – Contraction of facial muscles Disease: Tetanus



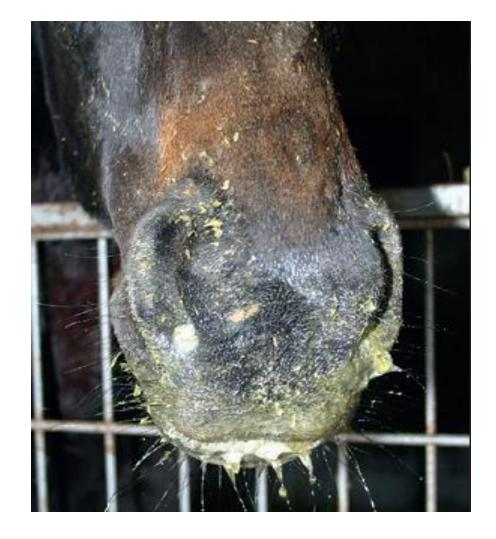

Signs: Bilateral mucopurulent nasal discharges – Drooling of food Enlarged and abscessed submandibular lymph node in foal – Enlarged face – Bilateral Mucopurulent nasal discharges

**Disease: Strangles** 

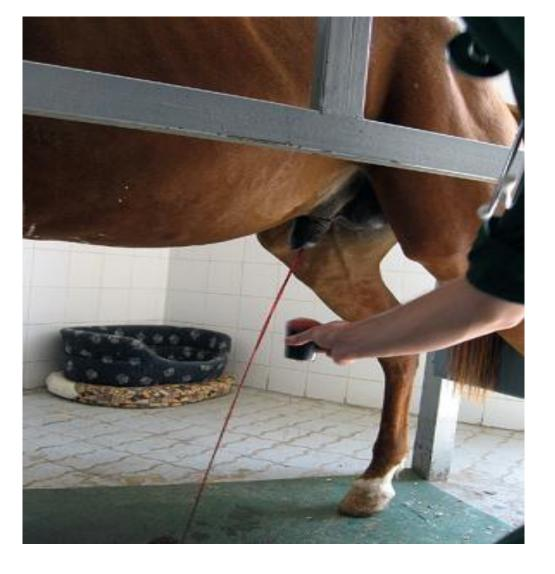

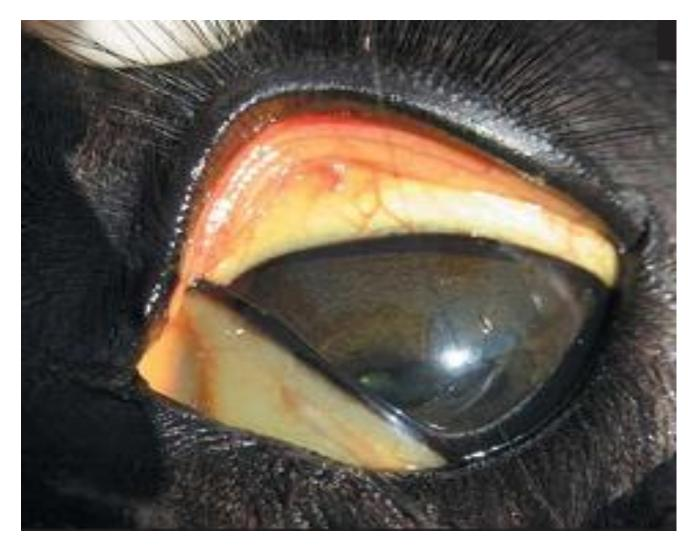

Signs: Icteric conjunctival mucous membrane Bloody urine

**Disease: Equine Babesiosis** 

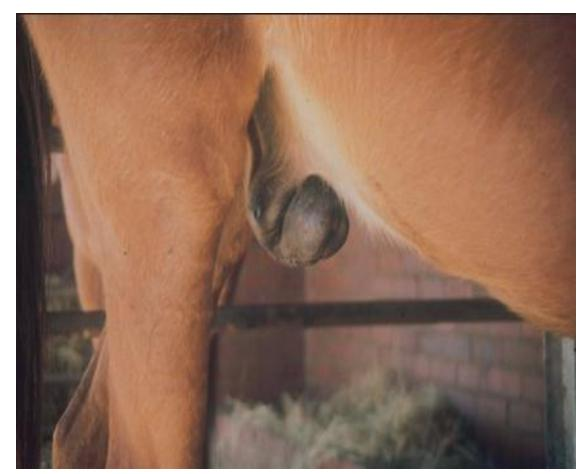



Signs: Severe emaciation – appearance of ribs – Dull mentation – Hollow flank region – Ventral abdominal edema Scrotal edema – Ventral abdominal edema

**Disease:** Dourine (Equine Trypanosomiasis)

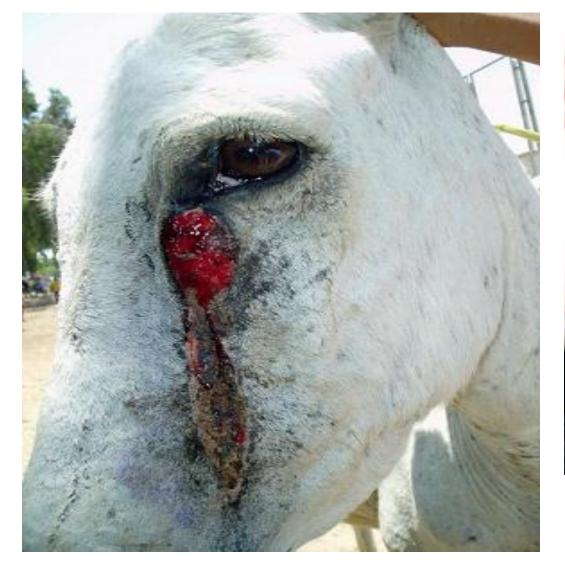

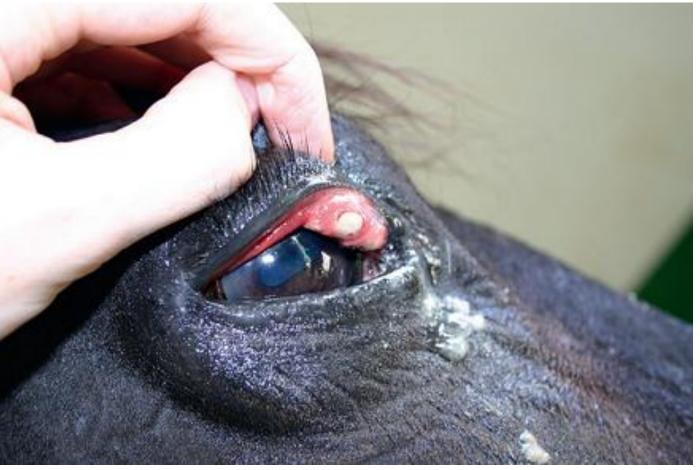

Signs: Yellow granule at upper conjunctival mucous membrane – Subcutaneous edema of eye lids

Ulcer with severe dermatitis and exudation of skin under medial canthus of eye Disease: Equine Habronemiasis

## Clinical Cases

Dogs

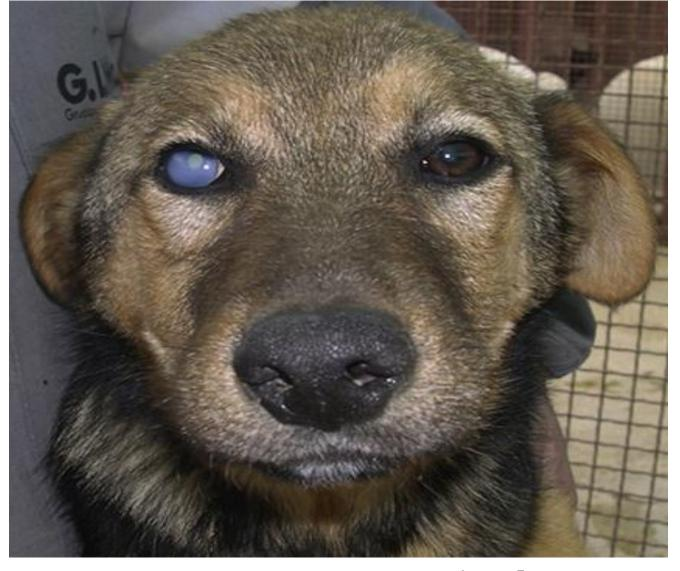

Signs: Corneal edema – Corneal opacity (Blue eye) – Serous nasal discharges

**Disease:** Infectious Canine Hepatitis

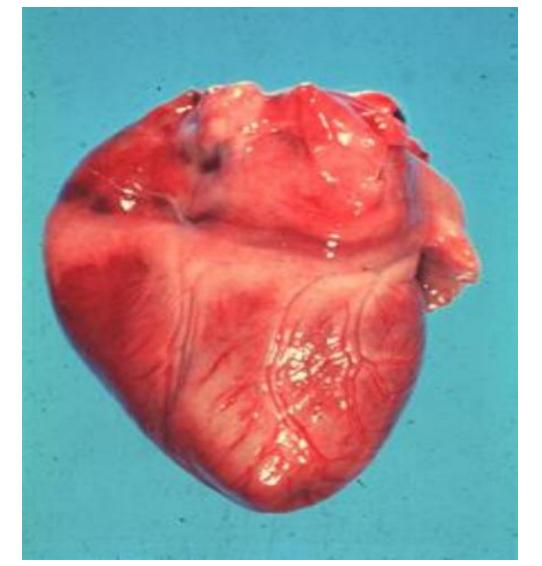

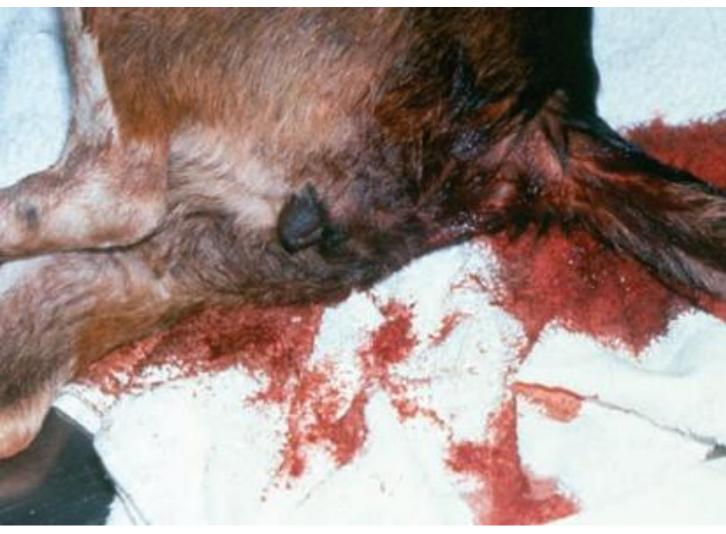

Signs: Severe bloody diarrhea Severe myocarditis

**Disease:** Canine Parvovirus Enteritis

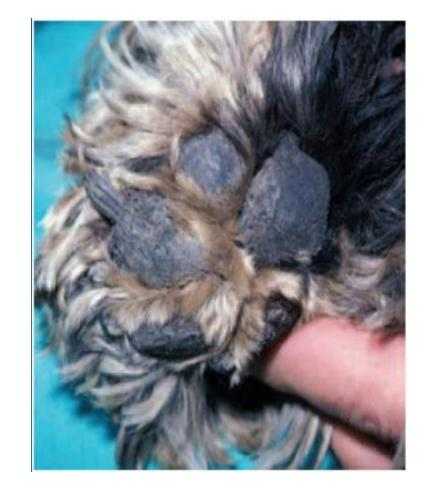

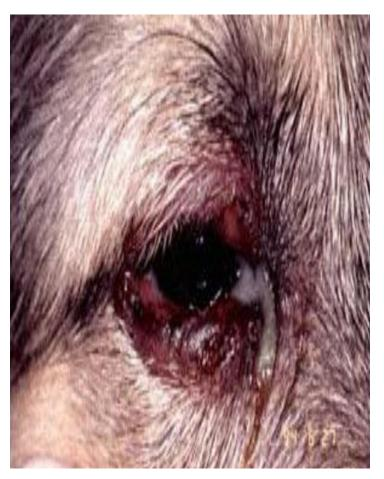

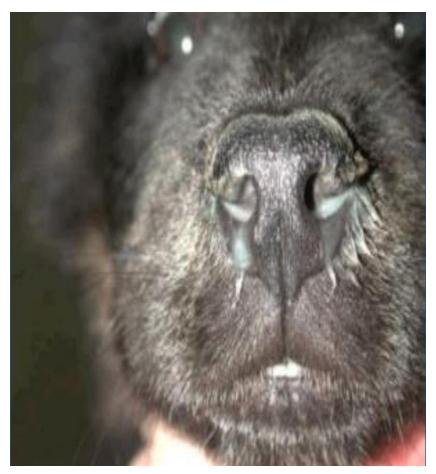

Signs: Bilateral mucopurulent nasal discharge Mucopurulent ocular discharges – Inflamed conjunctival mucous membrane

Digital hyperkeratosis with hardening of paws Disease: Canine Distemper





Signs: Aggressive dog
Salivation – Paralysis – Dull mentation
Disease: Canine Rabies (Furious form)
Canine Rabies (Dumb form)

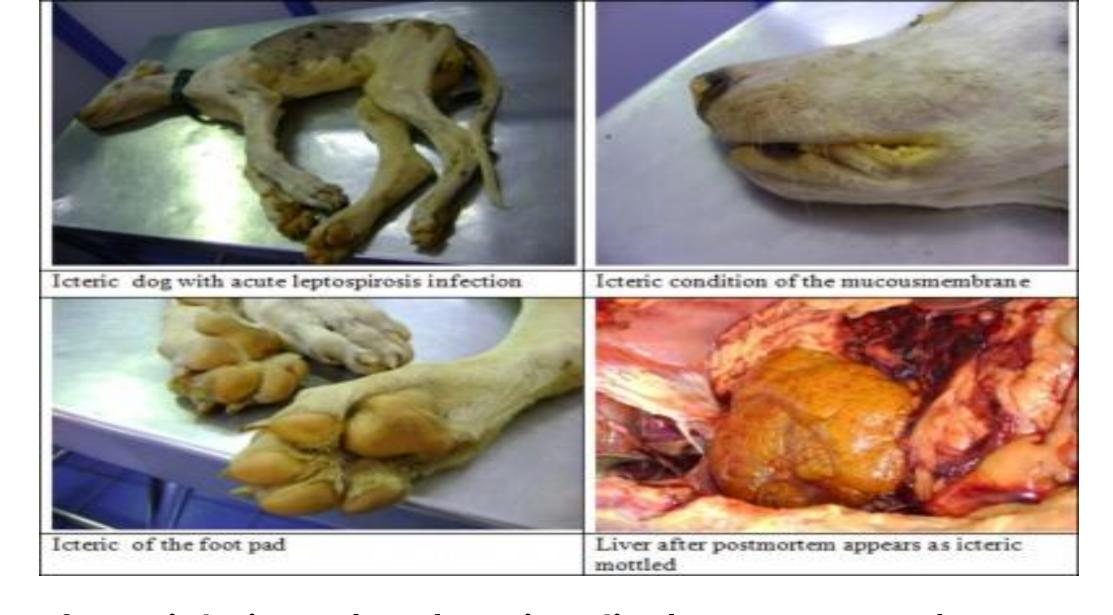

Signs: Sever icteric oral and conjunctival mucous membrane Disease: Canine Leptospirosis

# 

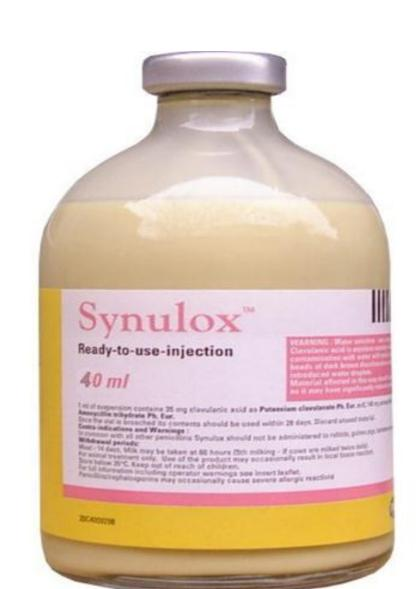

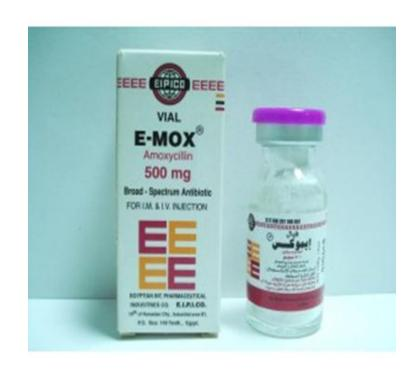

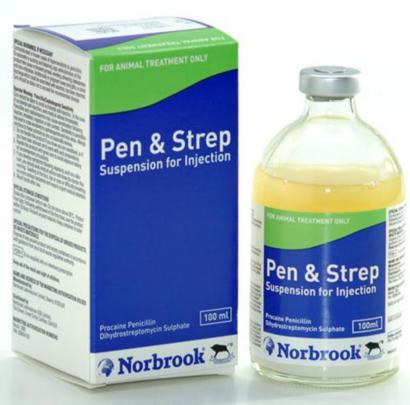

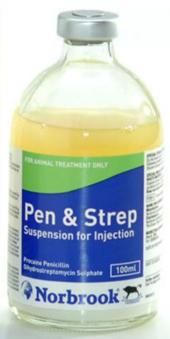

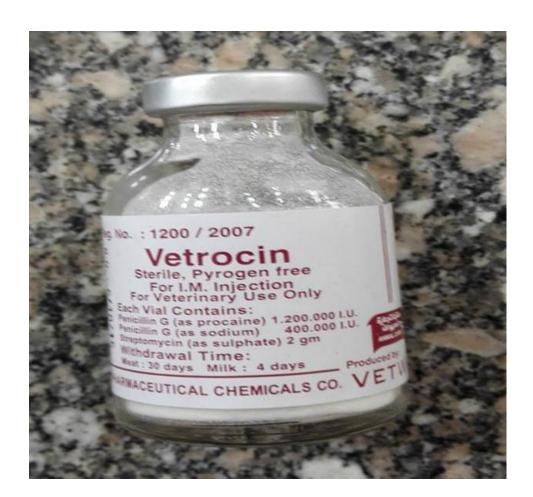

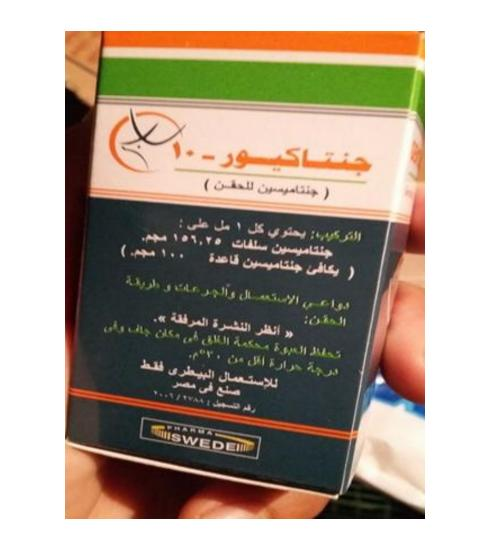

250 ml 300 mg/ml



Injectable Solution



Schering-Plough Animal Health

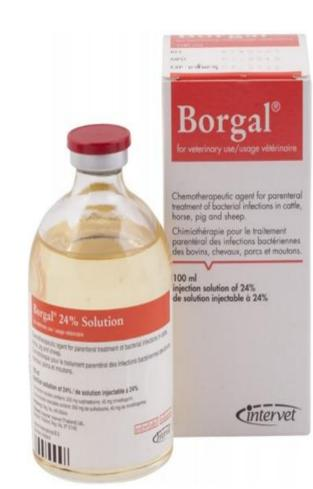









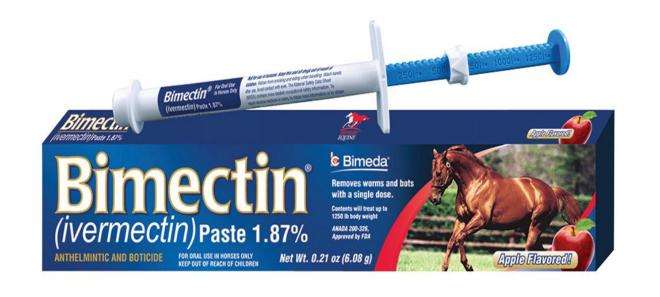

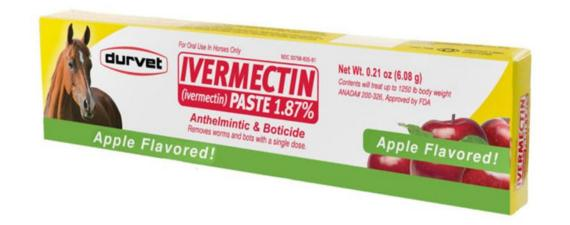

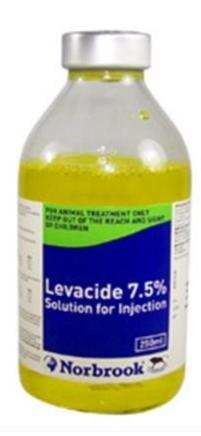





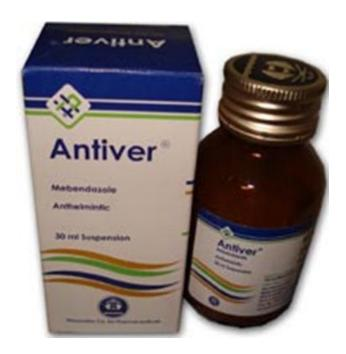



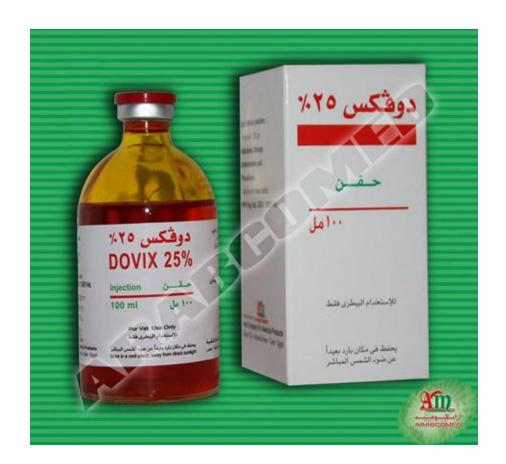

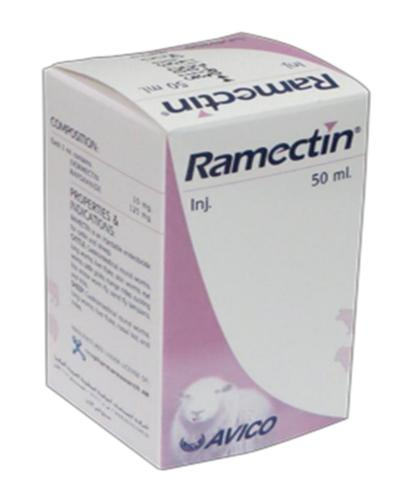



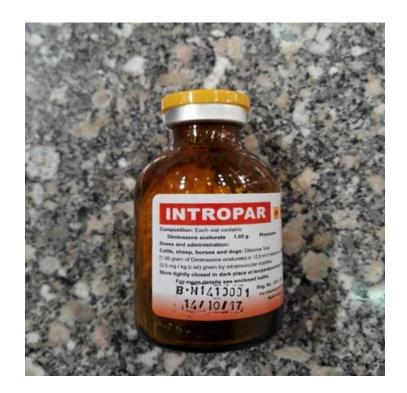

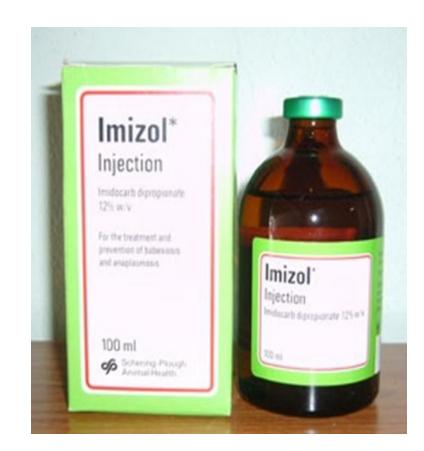

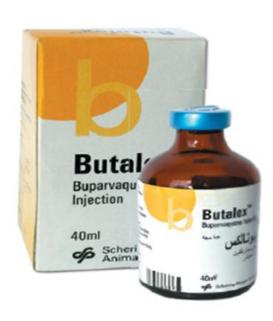

## CGIAGE





















